

Ref.: SET/SBPIDSR/BDR/2026-27/

Date: 03-07-2026

DEPARTMENT OF PROSTHODONTICS AND CROWN AND BRIDGE

Case Title: FEEDING PLATE			
Date: 8/7/2026	Patient Name: Archana (mother)	Age/Gender: 2hrs/male	OpNo: 45072
Chief complain: feeding problem			
Diagnosis: Bilateral cleft lip and cleft palate			
Treatment Plan: Feeding plate			
Treatment Done: Feeding plate			



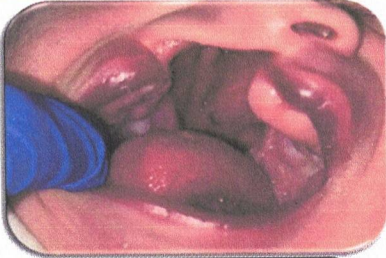

BILATERAL CLEFT LIP AND
CLEFT PALATE INTRAORAL
VIEW



PUTTY IMPRESSION



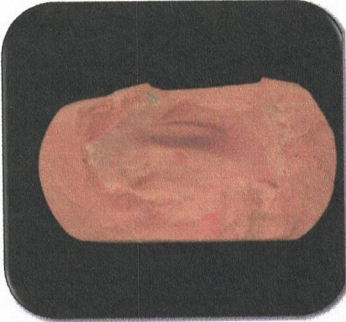

WORKING MODEL



FEEDING PLATE



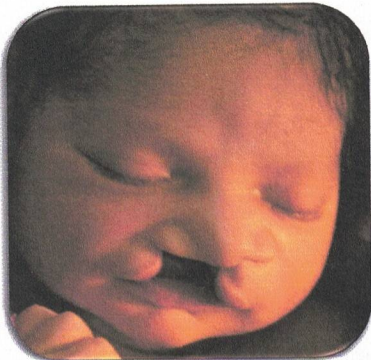

EXTRAORAL VIEW



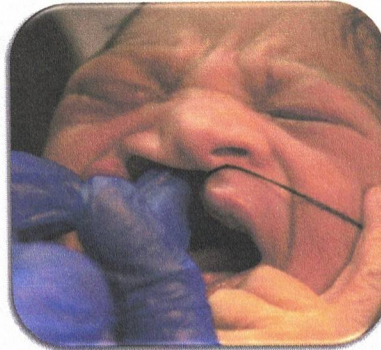

POST INSERTION OF
FEEDING PLATE


PROFESSOR & HOD
Dept. of Prosthodontics & Maxillofacial Implantology
SB Patil Institute for Dental Sciences & Research
BIDAR, KARNATAKA.


PRINCIPAL
S.B. Patil Institute For
Dental Sciences & Research
Naubad, Bidar-585402 (K.S)

Ref.: SET/SBPIDSR/BDR/2026-27/

Date: 03-07-2026

DEPARTMENT OF PROSTHODONTICS AND CROWN AND BRIDGE

Patient name : Irfan

Age : 38M

Op No. 3072



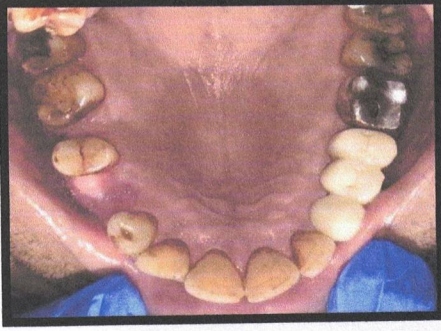

MAXILLARY PRE-OP
VIEW



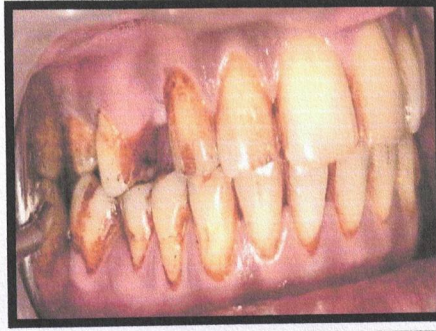

PRE-OP RIGHT LATERAL
VIEW



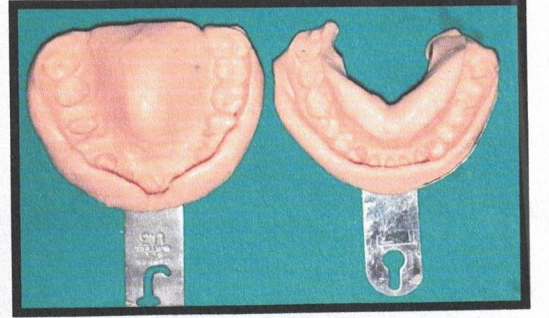

DIAGNOSTIC
IMPRESSION



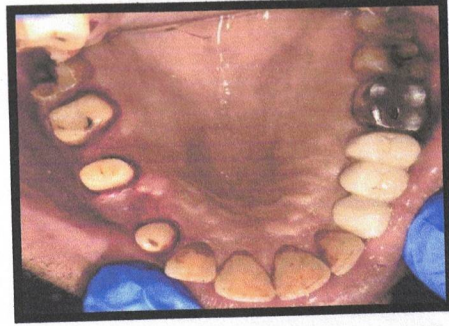

TOOTH PREPARATION
WRT 13-15-17



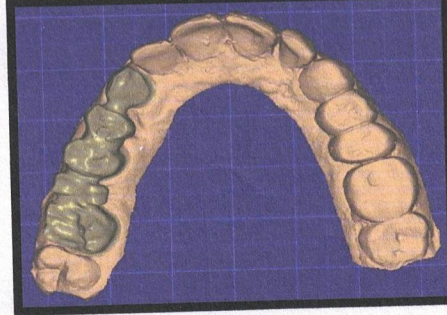

VIRTUAL DIAGNOSTIC
WAX-UP



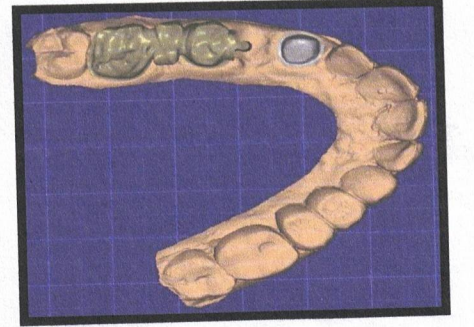

CAD DESIGN OF
MAXILLARY COMPONENT


PROFESSOR & HOD
Dept. of Prosthodontics & Maxillofacial Implantology
SB Patil Institute for Dental Sciences & Research
BIDAR, KARNATAKA.


PRINCIPAL
S.B. Patil Institute For
Dental Sciences & Research
Naubad, Bidar-585402 (K.S)

Ref.: SET/SBPIDSR/BDR/2026-27/

Date: 03-07-2026

DEPARTMENT OF PROSTHODONTICS AND CROWN AND BRIDGE

Patient name : Irfan

Age : 38M

Op No. 3072



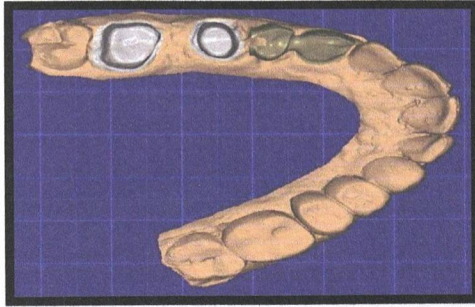

CAD DESIGN OF
FEMLE COMPONENT



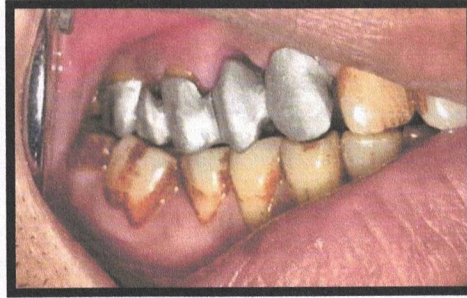

METALTRY-IN



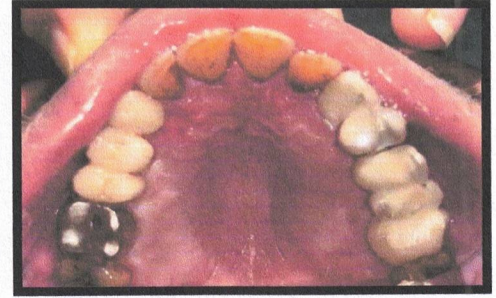

POST-OPVIEW



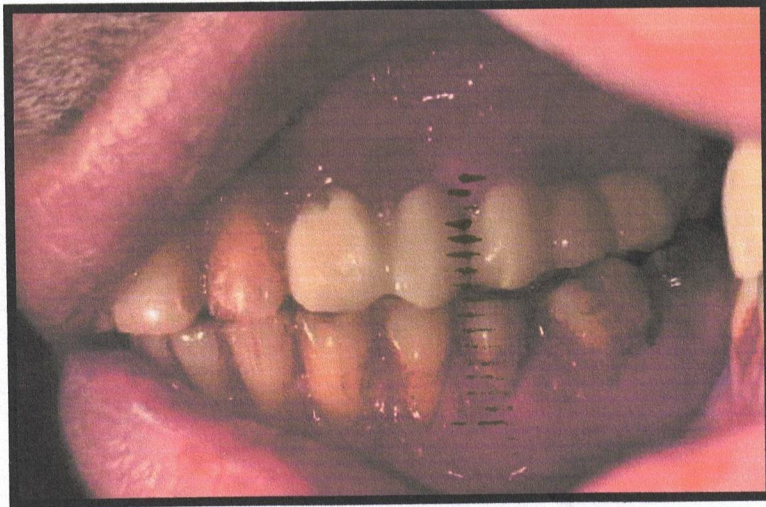

CEMENTATIONWRT13-15-17


PROFESSOR & HOD
Dept. of Prosthodontics & Maxillofacial Implantology
SB Patil Institute for Dental Sciences & Research
BIDAR, KARNATAKA.


PRINCIPAL
S.B. Patil Institute For
Dental Sciences & Research
Naubad, Bidar-585402 (K.S)



Estd.: 1991

SOMANATH EDUCATIONAL TRUST'S

ಎಸ್. ಬಿ. ಪಾಟೀಲ ದಂತ ಮಹಾವಿದ್ಯಾಲಯ ಮತ್ತು ಸಂಶೋಧನಾ ಸಂಸ್ಥೆ ಬೀದರ

S. B. PATIL INSTITUTE FOR DENTAL SCIENCES & RESEARCH,

NAUBAD, BIDAR – 585 402 (KARNATAKA)

(Accredited by National Assessment & Accreditation Council (NAAC))

(Recognized by National Dental Commission & Affiliated to Rajiv Gandhi University of Health Sciences)

Email: principalsbpdch@yahoo.co.in Website: www.sbpatil dentalcollege.in

Phone: 08482-232101, Fax: 08482-232101

Ref.: SET/SBPIDSR/BDR/2026-27/

Date: 03-07-2026

DEPARTMENT OF CONSERVATIVE DENTISTRY AND
ENDODONTICS

NAME: SADIQ

OPD NO:8666

VITAL BLEACHING CASE



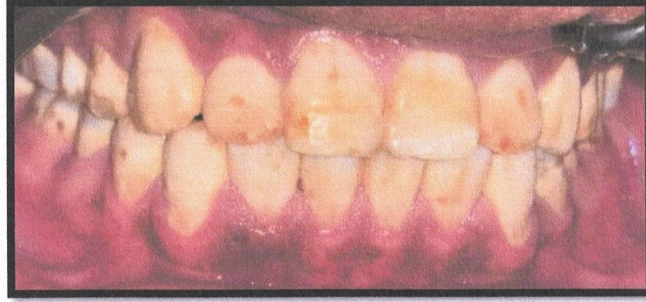

PRE OP PHOTOGRAPH



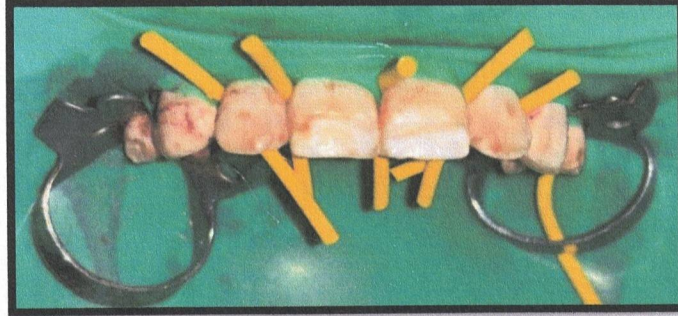

APPLICATION OF MC INN'S SOLUTION



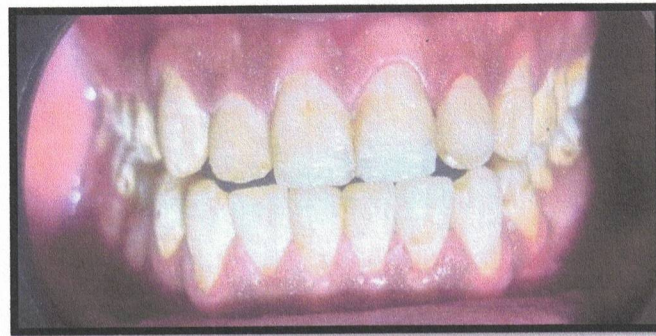

POST OP PHOTOGRAPH

PRINCIPAL

S. B. Patil Institute for
Dental Science & Research
NAUBAD, BIDAR-585402
(Karnataka)

Dept. of Conservative
Dentistry & Endodontics
S.B. Patil Institute's
Dental Hospital, BIDAR



Estd.: 1991

SOMANATH EDUCATIONAL TRUST'S

ಎಸ್. ಬಿ. ಪಾಟೀಲ ದಂತ ಮಹಾವಿದ್ಯಾಲಯ ಮತ್ತು ಸಂಶೋಧನಾ ಸಂಸ್ಥೆ ಬೀದರ

S. B. PATIL INSTITUTE FOR DENTAL SCIENCES & RESEARCH,

NAUBAD, BIDAR – 585 402 (KARNATAKA)

(Accredited by National Assessment & Accreditation Council (NAAC))

(Recognized by National Dental Commission & Affiliated to Rajiv Gandhi University of Health Sciences)

Email: principalsbpdch@yahoo.co.in Website: www.sbpatilcollege.in

Phone: 08482-232101, Fax: 08482-232101

Ref.: SET/SBPIDSR/BDR/2026-27/

Date: 03-07-2026

**DEPARTMENT OF CONSERVATIVE DENTISTRY AND
ENDODONTICS**

**NAME: ZOYA BEGUM
OPD NO:273**

APEXIFICATION CASE



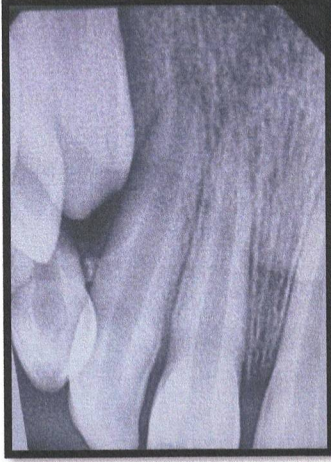

PRE OP PHOTOGRAPH



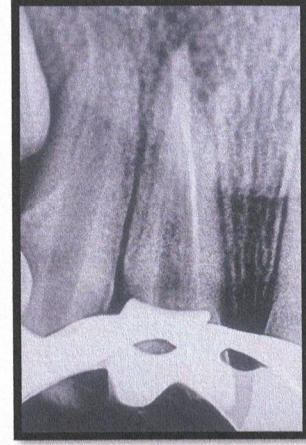

**PHOTOGRAPH OF MTA PLUG
PLACEMENT IN RELATION TO 11**



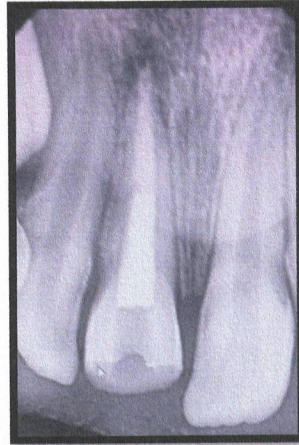

**POST OBTURATION PHOTOGRAPH
DONE IN RELATION TO 11**

*Dept. of Conservative
Dentistry & Endodontics
S.B. Patil Institute's
Dental Hospital, BIDAR*

[Signature]
PRINCIPAL
S. B. Patil Institute for
Dental Science & Research
NAUBAD, BIDAR-585402
(Karnataka)



SOMANATH EDUCATIONAL TRUST'S

ಎಸ್. ಬಿ. ಪಾಟೀಲ ದಂತ ಮಹಾವಿದ್ಯಾಲಯ ಮತ್ತು ಸಂಶೋಧನಾ ಸಂಸ್ಥೆ ಬೀದರ

S. B. PATIL INSTITUTE FOR DENTAL SCIENCES & RESEARCH,

NAUBAD, BIDAR – 585 402 (KARNATAKA)

(Accredited by National Assessment & Accreditation Council (NAAC))

(Recognized by National Dental Commission & Affiliated to Rajiv Gandhi University of Health Sciences)

Email: principalsbpdch@yahoo.co.in Website: www.sbpatil dentalcollege.in

Phone: 08482-232101, Fax: 08482-232101

Estd.: 1991

Ref.: SET/SBPIDSR/BDR/2026-27/

Date: 03-07-2026



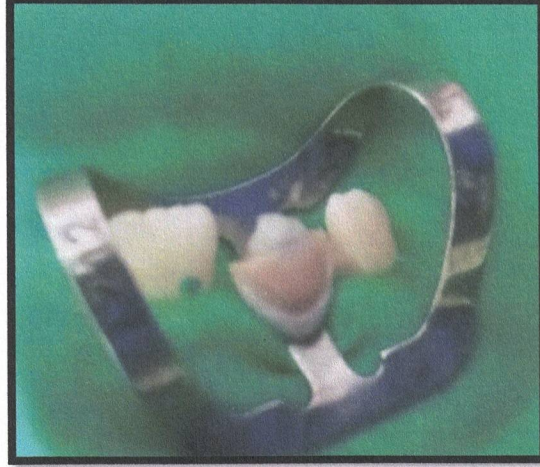

**VENEER PREPERATION
DONE IN RELATION 11**



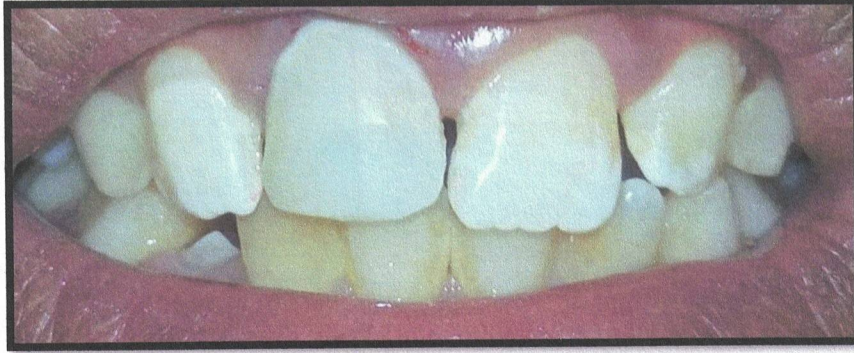

**DIRECT COMPOSITE VENEER
DONE IN RELATTION TO 11**

*Dept. of Conservative
Dentistry & Endodontics
S. B. Patil Institute's
Dental Hospital, BIDAR*

Patil
PRINCIPAL
S. B. Patil Institute for
Dental Science & Research
NAUBAD, BIDAR-58
(Karnataka)



SOMANATH EDUCATIONAL TRUST'S

ಎಸ್. ಬಿ. ಪಾಟೀಲ ದಂತ ಮಹಾವಿದ್ಯಾಲಯ ಮತ್ತು ಸಂಶೋಧನಾ ಸಂಸ್ಥೆ ಬೀದರ

S. B. PATIL INSTITUTE FOR DENTAL SCIENCES & RESEARCH

BIDAR – 585 402 (KARNATAKA)

Accredited by National Assessment & Accreditation Council (NAAC)

(Recognized by National Dental Commission & Affiliated to Rajiv Gandhi University of Health Sciences)

Email: principalsbpdch@yahoo.co.in, Website: www.sbpatilcollege.in

Ph.: 08482-232101, Fax: 08482-232101

std.: 1991

Ref.: SET/SBPIDSR/BDR/2026-27/

Date: 03-07-2026

DEPARTMENT OF ORTHODONTICS & DENTOFACIAL ORTHOPEDICS

NAME: ANAND
O.P.D. No. : 31541
ORTHO No. :1368

AGE: 15
SEX: M
DATE:

EXTRAORAL PHOTOGRAPHS WITH TWIN BLOCK



FRONTAL



SMILING



RIGHT OBLIQUE



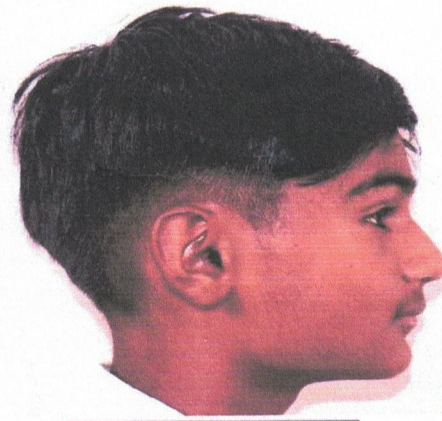

RIGHT PROFILE


Dr. Chandrashekhargouda Patil
Professor & HOD. Dept. of Orthodontics
& Dentofacial Orthopedics
S.B. Patil Institute For Dental
Sciences & Research
BIDAR-585402 (Karnataka)


PRINCIPAL
S.B. Patil Institute For
Dental Sciences & Research
Naubad, Bidar-585402 (K.S.)

Ref.: SET/SBPIDSR/BDR/2026-27/

Date: 03-07-2026

DEPARTMENT OF ORTHODONTICS & DENTOFACIAL ORTHOPEDICS

NAME: ANAND
O.P.D. No. : 31541
ORTHO No. :1368

AGE: 15
SEX: M
DATE:

INTRA-ORAL P PHOTOGRAPHS WITH TWIN BLOCK



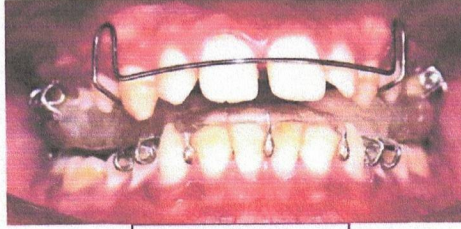

FRONT SIDE



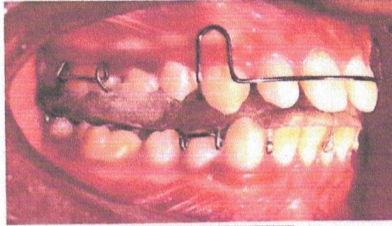

RIGHT SIDE



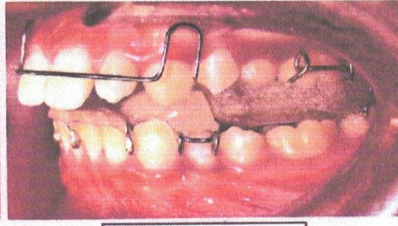

LEFT SIDE



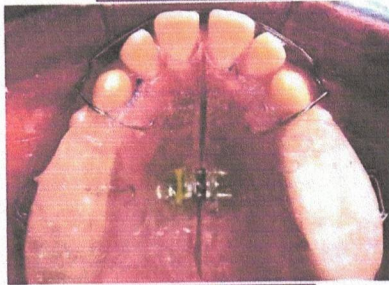

UPPER OCCLUSAL



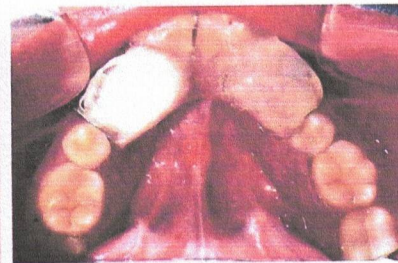

LOWER OCCLUSAL


Dr. Chandrashekhargouda Patil
Professor & HOD. Dept. of Orthodontics
& Dentofacial Orthopedics
S.B. Patil Institute For Dental
Sciences & Research
Bidar-585402 (Karnataka)


PRINCIPAL
S.B. Patil Institute For
Dental Sciences & Research
Naubad, Bidar-585402 (K.S)



SOMANATH EDUCATIONAL TRUST'S

ಎಸ್. ಬಿ. ಪಾಟೀಲ ದಂತ ಮಹಾವಿದ್ಯಾಲಯ ಮತ್ತು ಸಂಶೋಧನಾ ಸಂಸ್ಥೆ ಬೀದರ

S. B. PATIL INSTITUTE FOR DENTAL SCIENCES & RESEARCH

BIDAR – 585 402 (KARNATAKA)

Accredited by National Assessment & Accreditation Council (NAAC)

(Recognized by National Dental Commission & Affiliated to Rajiv Gandhi University of Health Sciences)

Email: principalsbpdch@yahoo.co.in, Website: www.sbpatilcollege.in

Ph.: 08482-232101, Fax: 08482-232101

std.: 1991

Ref.: SET/SBPIDSR/BDR/2026-27/

Date: 03-07-2026

DEPARTMENT OF ORTHODONTICS & DENTOFACIAL ORTHOPEDICS

NAME: ANAND
O.P.D. No. : 31541
ORTHO No. :1368

AGE: 15
SEX: M
DATE:

VTO




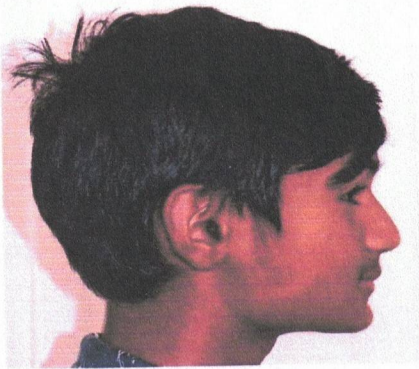

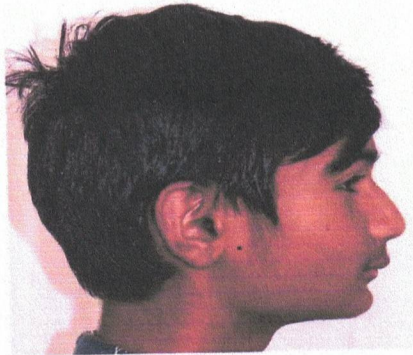

Dr. Chandrashekhargouda Patil
Professor & HOD. Dept. of Orthodontics
& Dentofacial Orthopedics
S.B. Patil Institute For Dental
Sciences & Research
BIDAR-585402 (Karnataka)


PRINCIPAL
S.B. Patil Institute For
Dental Sciences & Research
Naubad, Bidar-585402 (K.S)

Ref.: SET/SBPIDSR/BDR/2026-27/

Date: 03-07-2026

DEPARTMENT OF ORTHODONTICS & DENTOFACIAL ORTHOPEDICS

NAME: ANAND
O.P.D. No. : 31541
ORTHO No. :1368

AGE: 15
SEX: M
DATE:

4 months post twin block, extra oral photographs



FRONTAL



SMILING



RIGHT OBLIQUE



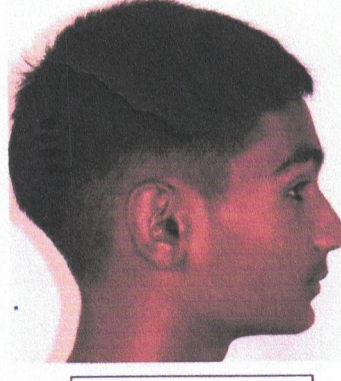

RIGHT PROFILE


Dr. Chandrashekhargouda Patil
Professor & HOD. Dept. of Orthodontics
& Dentofacial Orthopedics
S.B. Patil Institute For Dental
Sciences & Research
Bidar-585402 (Karnataka)


PRINCIPAL
S.B. Patil Institute For
Dental Sciences & Research
Naubad, Bidar-585402 (K.S)

Ref.: SET/SBPIDSR/BDR/2026-27/

Date: 03-07-2026

DEPARTMENT OF ORTHODONTICS & DENTOFACIAL ORTHOPEDICS

NAME: ANAND
O.P.D. No. : 31541
ORTHO No. :1368

AGE: 15
SEX: M
DATE:

4 months post twin block, 2mm advancement



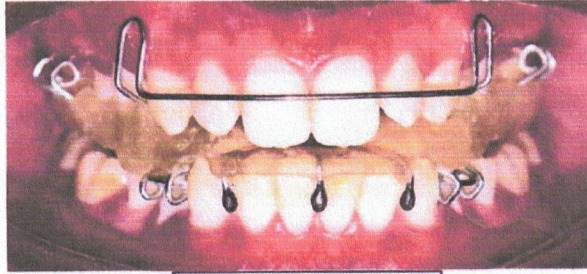

FRONT SIDE



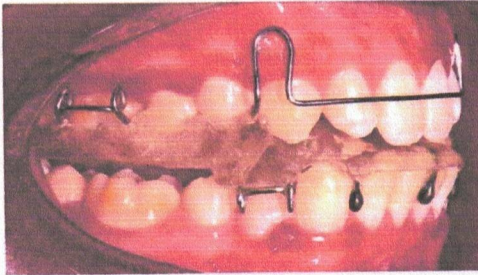

RIGHT SIDE



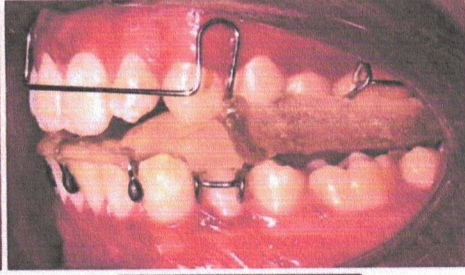

LEFT SIDE



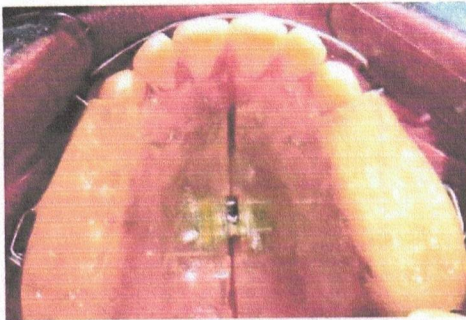

UPPER OCCLUSAL



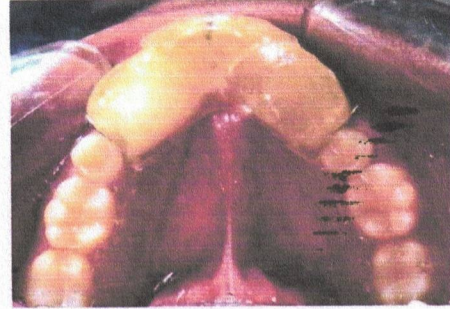

LOWER OCCLUSAL


Dr. Chandrasekhargouda Patil
Professor & HOD. Dept. of Orthodontics
& Dentofacial Orthopedics
S. B. Patil Institute For Dental
Sciences & Research
Bidar-585402 (Karnataka)


PRINCIPAL
S.B. Patil Institute For
Dental Sciences & Research
Naubad, Bidar-585402 (K.S)

Ref.: SET/SBPIDSR/BDR/2026-27/

Date: 03-07-2026

DEPARTMENT OF ORTHODONTICS & DENTOFACIAL ORTHOPEDICS

NAME: ANAND
O.P.D. No. : 31541
ORTHO No. :1368

AGE: 15
SEX: M
DATE:

4 months post twin block, intra oral photographs



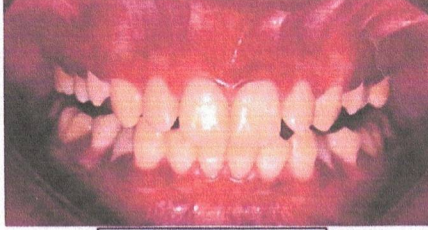

FRONT SIDE



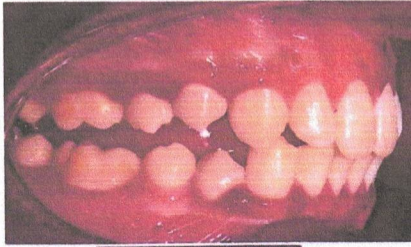

RIGHT SIDE



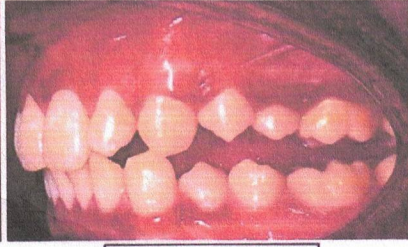

LEFT SIDE

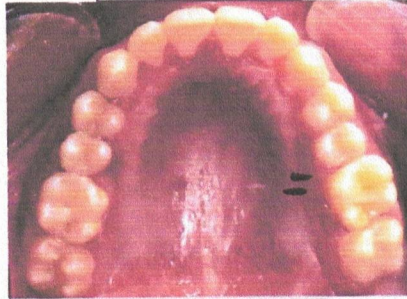

UPPER OCCLUSAL



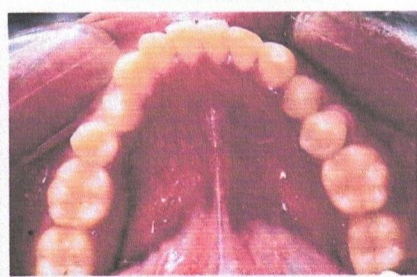

LOWER OCCLUSAL


Dr. Chandrashekhargouda Patil
Professor & HOD. Dept. of Orthodontics
& Dentofacial Orthopedics
S.B. Patil Institute For Dental
Sciences & Research
BIDAR-585402 (Karnataka)


PRINCIPAL
S.B. Patil Institute For
Dental Sciences & Research
Naubad, Bidar-585402 (K.S)

Ref.: SET/SBPIDSR/BDR/2026-27/

Date: 03-07-2026

DEPARTMENT OF ORTHODONTICS & DENTOFACIAL ORTHOPEDICS

NAME: ANAND

O.P.D. No. : 31541

ORTHO No. :1368

AGE: 15

SEX: M

DATE:

INTRA-ORAL PRE-TREATMENT PHOTOGRAPHS



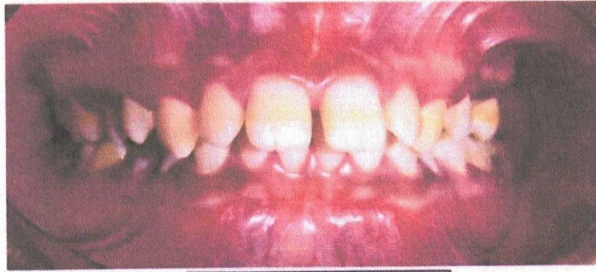

FRONT SIDE



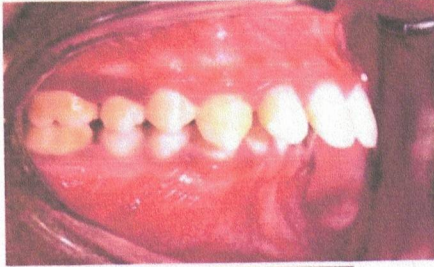

RIGHT SIDE



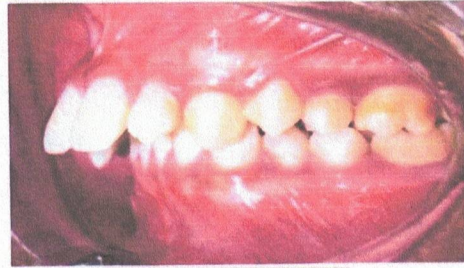

LEFT SIDE



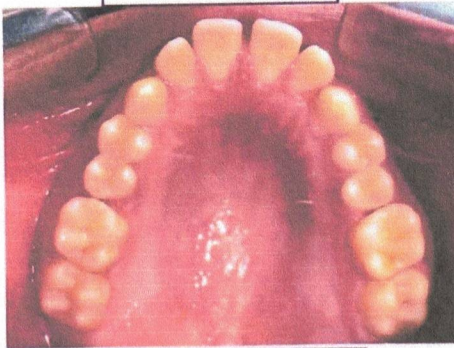

UPPER OCCLUSAL



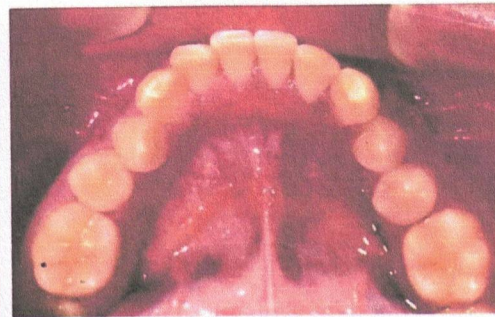

LOWER OCCLUSAL


Dr. Chandrashekhargouda Patil
Professor & HOD. Dept. of Orthodontics
& Dentofacial Orthopedics
S.B. Patil Institute For Dental
Sciences & Research
BIDAR-585402 (Karnataka)


PRINCIPAL
S.B. Patil Institute For
Dental Sciences & Research
Naubad, Bidar-585402 (K.S)

Ref.: SET/SBPIDSR/BDR/2026-27/

Date: 03-07-2026

Department of Oral & Maxillofacial Surgery

Pt:name-Ramesh Malgi

Opdno-21573

Age-38/ M

Diagnosis-Reduced vestibular depth

Rx-vestibuloplasty



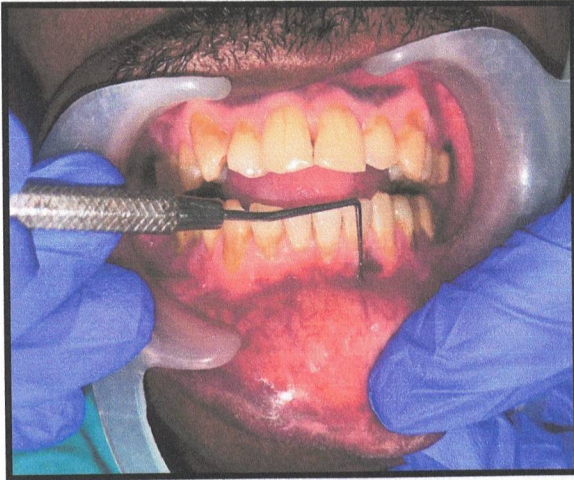

Preoperative



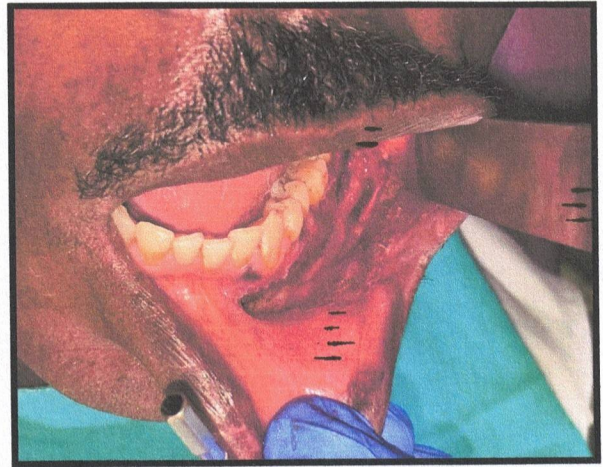

Intraoperative



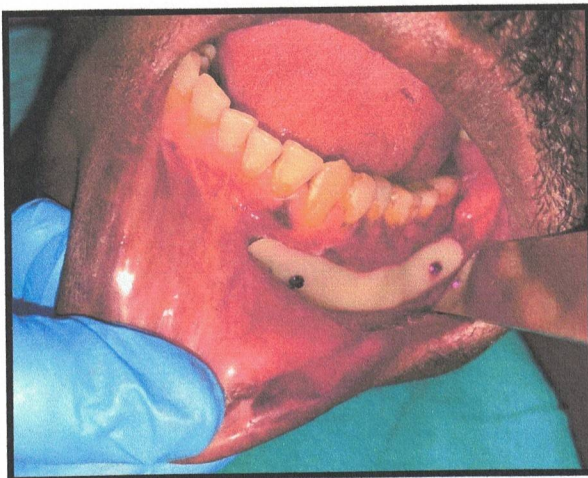

Intraoperative



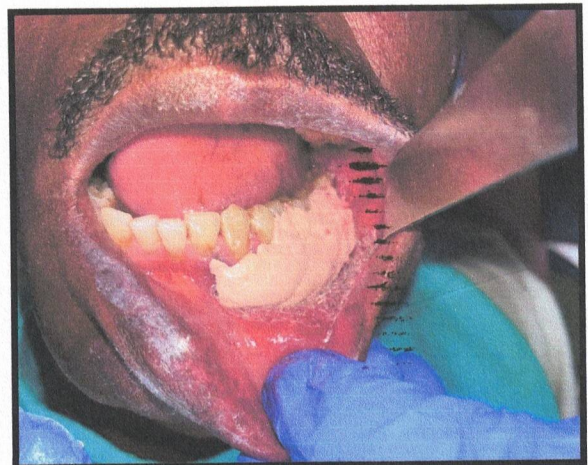

Postoperative

Deepak
Dept. of Oral & Maxillofacial Surgery
S.B.Patil Dental College & Hospital
BIDAR

Patil
PRINCIPAL
S.B. Patil Institute For
Dental Sciences & Research
Naubad, Bidar-585402 (K.S)



Estd.: 1991

ಎಸ್. ಬಿ. ಪಾಟೀಲ ದಂತ ಮಹಾವಿದ್ಯಾಲಯ ಮತ್ತು ಸಂಶೋಧನಾ ಸಂಸ್ಥೆ ಬೀದರ

S. B. PATIL INSTITUTE FOR DENTAL SCIENCES & RESEARCH

BIDAR – 585 402 (KARNATAKA)

Accredited by National Assessment & Accreditation Council (NAAC)

(Recognized by National Dental Commission & Affiliated to Rajiv Gandhi University of Health Sciences)

Email: principalsbpdch@yahoo.co.in, Website: www.sbpatilcollege.in

Ph.: 08482-232101, Fax: 08482-232101

Ref.: SET/SBPIDSR/BDR/2026-27/

Date: 03-08-2026

DENTAL HOSPITAL OPD

JULY - 2026

MONTH	NEW PATIENTS	OLD PATIENTS	TOTAL
JUNE-2026	3440	3136	6576

Prof. & Head
Dept. of Oral Medicine
and Radiology
S.B. Patil Dental Hospital
BIDAR-585402


PRINCIPAL
S. B. Patil Institute for
Dental Science & Research
NAUBAD, BIDAR-585402
(Karnataka)

Ref.: SET/SBPIDSR/BDR/2026-27/

Date: 03-07-2026

Department of oral medicine and radiology SPECIAL - CASE



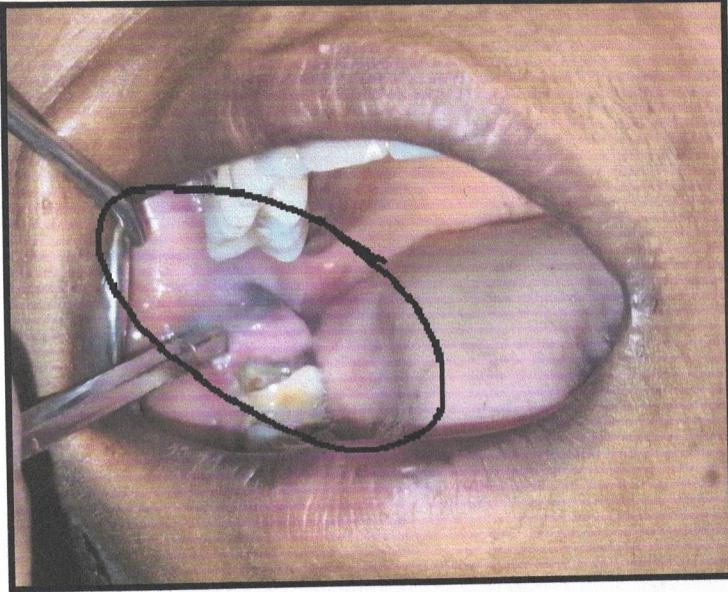

**Irritational
Fibroma**



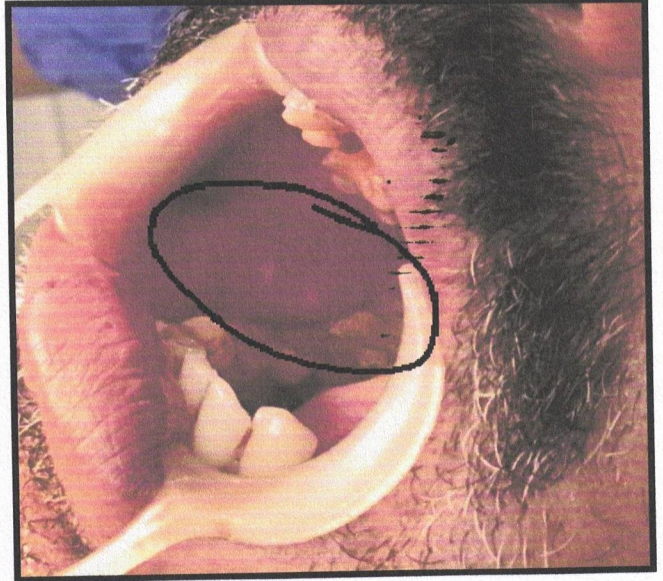

**Herpetic
Zoster**


Prof. & Head
Dept. of Oral Medicine
and Radiology
S.B. Patil Dental Hospital
BIDAR-585402


PRINCIPAL
S.B. Patil Institute For
Dental Sciences & Research
Naubad, Bidar-585402 (K.S)

Ref.: SET/SBPIDSR/BDR/2026-27/

Date : 3/07/2026

DEPARTMENT OF PEDODONTICS

SPECIAL CASES of JULY - 2026

FULL MOUTH REBALITION CASE

PATIENT NAME: HAFSA

OPD NO: 7246

Age: 4yr/ F

CHIEF COMPLAINT: Pain while chewing food on both right and left side of the jaw

O/E: DC-54,64,74,84

Loss of enamel with 55,65,75,85 due to food pouching

TREATMENT: Glass inomer restorations with 54,64,74,84

Stainless steel crown 55,65,75,85

PRE - OP



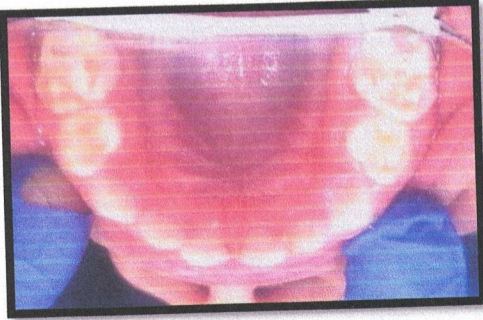

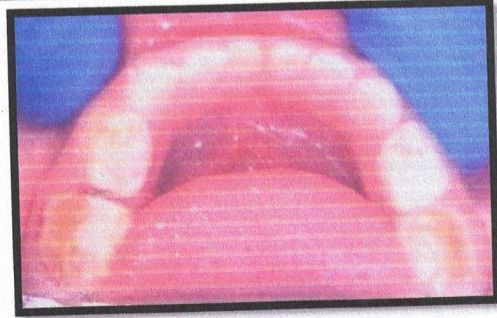

POST-OP



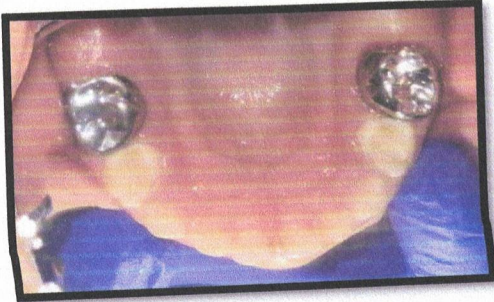

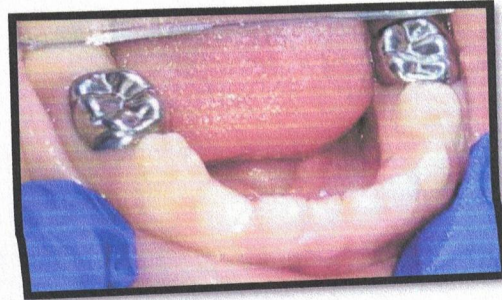

[Signature]
Dept. of Pedodontics
S. B. Patil Institute's
Dental Hospital - BIDAR

[Signature]
PRINCIPAL
S.B. Patil Institute For
Dental Sciences & Research
Naubad, Bidar-585402 (K.S)

Ref.: SET/SBPIDSR/BDR/2026-27/

Date : 3/07/2026

BULGY AND CURVY CANAL OF 45

PATIENT NAME: RANJANA

OPD NO: 031

Age: 10yr/ F

CHIEF COMPLAINT: Pain and swelling with lower right back region of the jaw

O/E: Deep dentinal caries and hypoplastic teeth 45

Submandibular space infection

R/E: Bulgy and curvy canal of 45

TREATMENT: Root canal treatment with 45



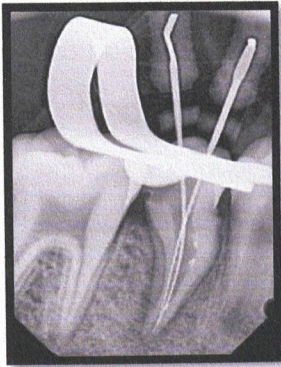

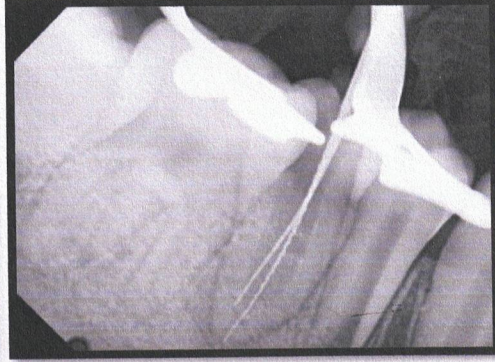

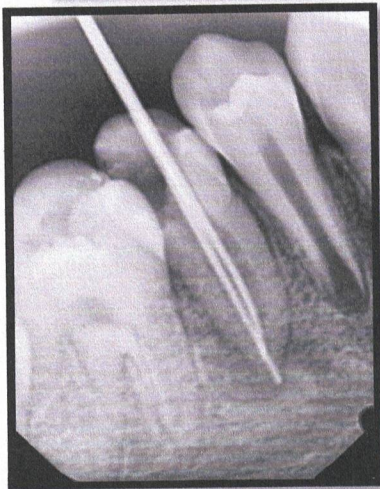

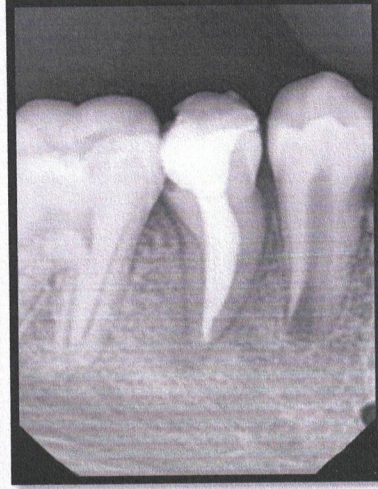

[Signature]
Dept. of Pedodontics
S. B. Patil Institute's
Dental Hospital BIDAR

[Signature]
PRINCIPAL
S.B. Patil Institute For
Dental Sciences & Research
Naubad, Bidar-585402 (K.S)

Ref.: SET/SBPIDSR/BDR/2026-27/

Date : 3/07/2026

PATIENT NAME: STALIN

OPD NO: 10609

Age: 8yr/ M

CHIEF COMPLAINT: Swelling with wer right back region of the jaw since 2 to 3 months

O/E: root stumps with 85, 75

R/E: cystic lesion with 85 region

Diagnosis: radicular cyst with 85

TREATMENT: Extraction of 85 followed by marsupialisation

PRE-OP



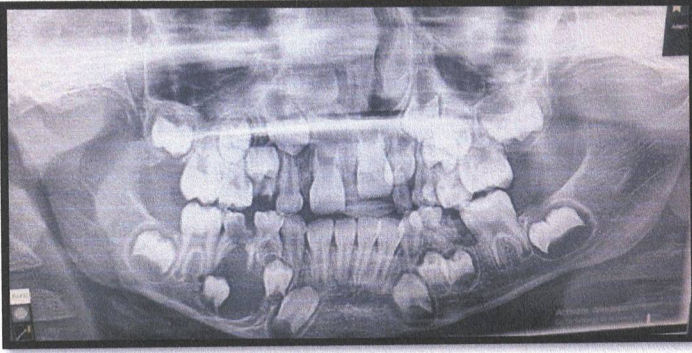

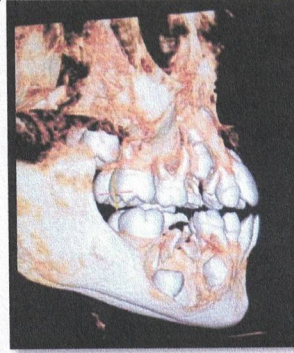

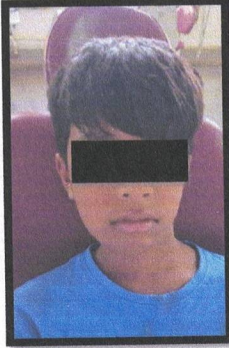

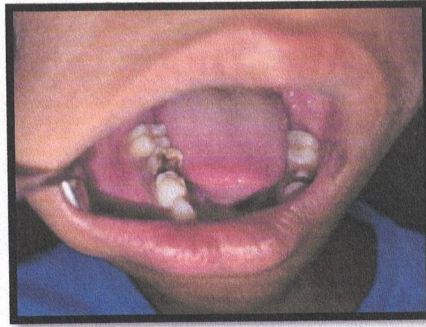

POST-OP



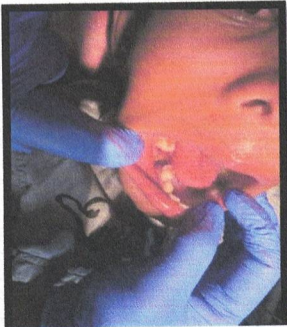

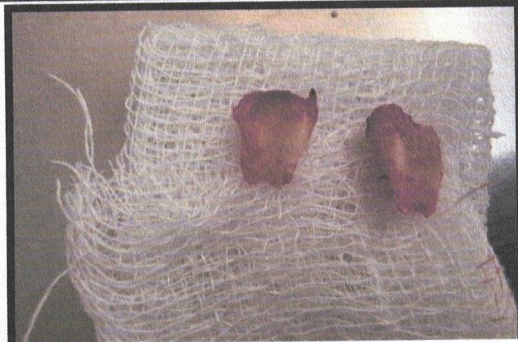

Dept. of Pedodontics
S. B. Patil Institute's
Dental Hospital, BIDAR

PRINCIPAL
S.B. Patil Institute For
Dental Sciences & Research
Naubad, Bidar-585402 (K.S)

Ref.: SET/SBPIDSR/BDR/2026-27/

Date: 03-07-2026

DEPARTMENT OF PERIODONTOLOGY SPECIAL CASE

Patient Name: Gopal

Age: 20 yrs

Special case: Canine exposure



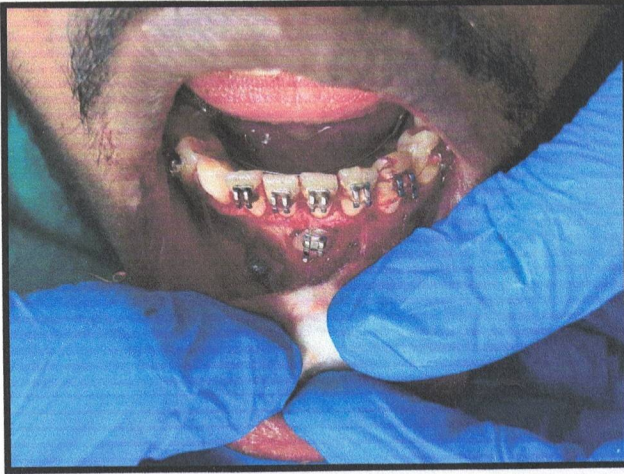

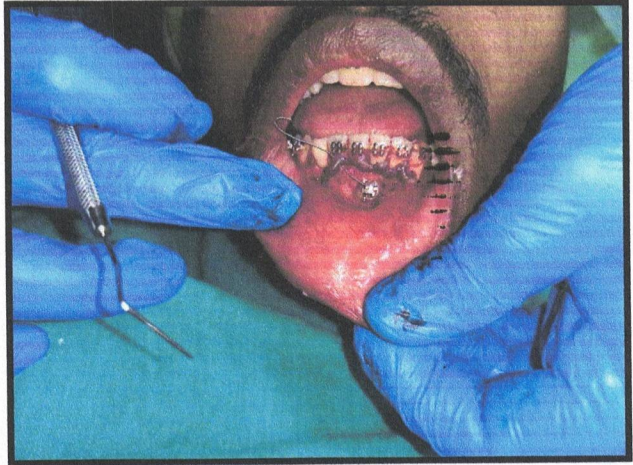

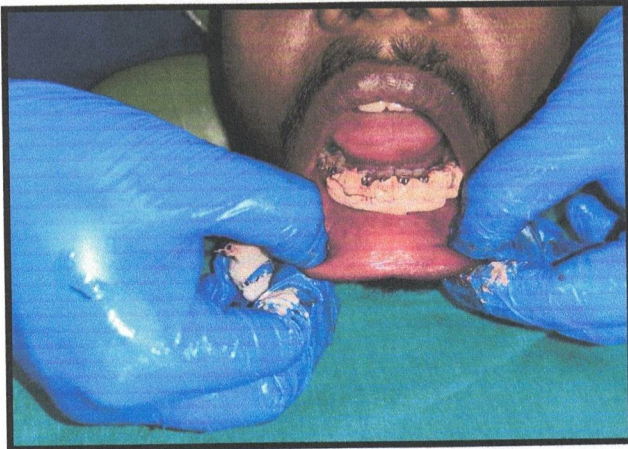

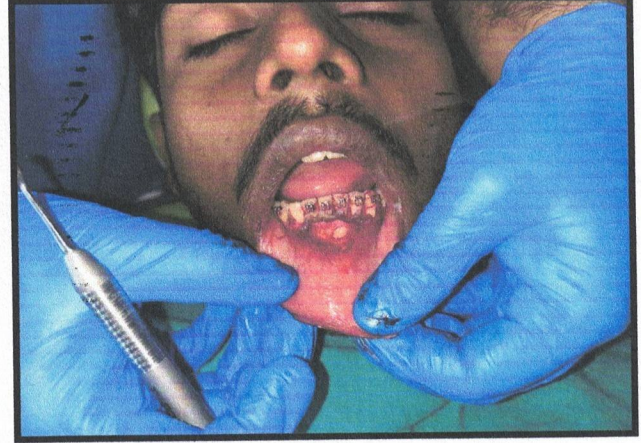

[Signature]
Prof. & Head
Dept. of Periodontics
S.B. Patil Institute For Dental
Sciences & Research, Bidar

[Signature]
PRINCIPAL
S.B. Patil Institute For
Dental Sciences & Research
Naubad, Bidar-585402 (K.S)