

Ref.: SET/SBPIDSR/BDR/2026-27/

Date : 15/06/2026

Department Of Orthodontics & Dentofacial Orthopedics

June - 2026

NAME: ANAND
O.P.D. No. : 31541
ORTHO No. :1368

AGE: 15
SEX: M
DATE:

EXTRAORAL PRE -TREATMENT PHOTOGRAPHS



FRONTAL



SMILING



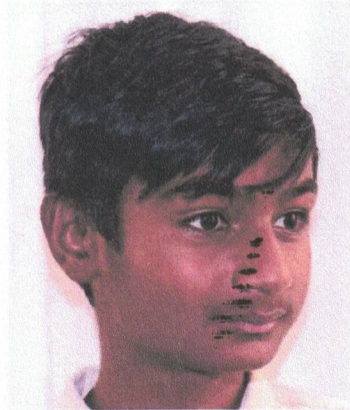

RIGHT OBLIQUE



RIGHT PROFILE


PROFESSOR & HOD
Department of Orthodontics &
Dentofacial Orthopedics
S.B. Patil Institute For Dental
Sciences & Research
BIDAR-585402 (Karnataka)


PRINCIPAL
S.B. Patil Institute For
Dental Sciences & Research
Naubad, Bidar-585402 (K.S)

Ref.: SET/SBPIDSR/BDR/2026-27/

Date: 29-06-2026

DEPARTMENT OF ORAL AND MAXILLOFACIAL SURGERY

Patient name: Sushil

OPD NO: 9181

Age: 15 years

Date: 29/06/26

Diagnosis: Pyogenic granuloma

Treatment: Surgical Excision



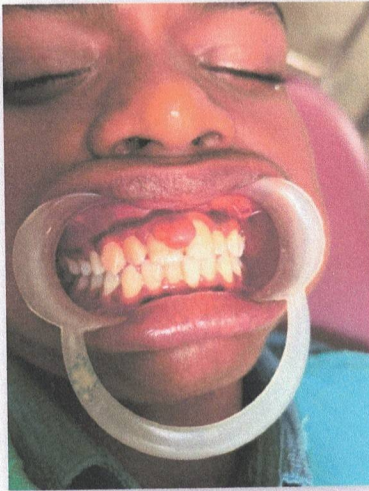

Pre operative



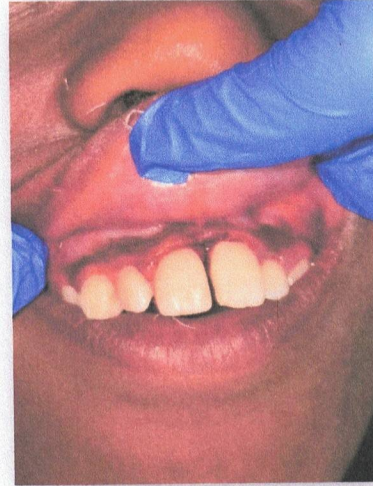

Post operative

Deepak
Dept. of Oral & Maxillofacial Surgery
S.B. Patil Dental College & Hospital
BIDAR

Patil
PRINCIPAL
S.B. Patil Institute For
Dental Sciences & Research
Naubad, Bidar-585402 (K.S)

Ref.: SET/SBPIDSR/BDR/2026-27/

Date : 15/06/2026

Patient Name: Lingayya

Age: 29 yrs

Special Case : Apicectomy




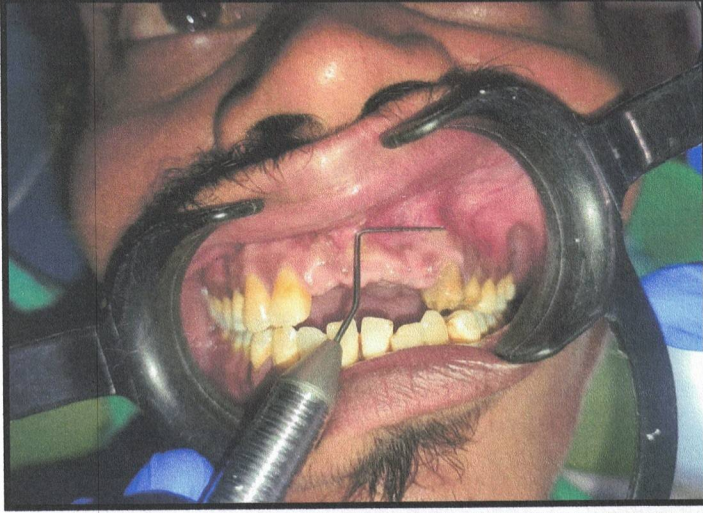

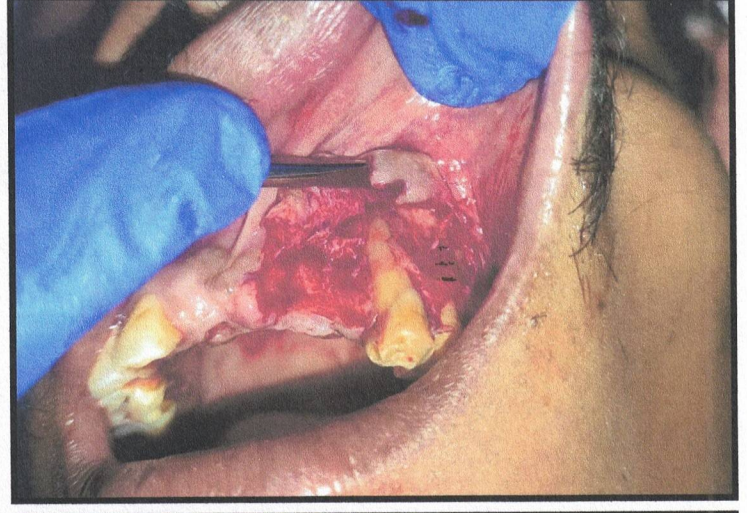

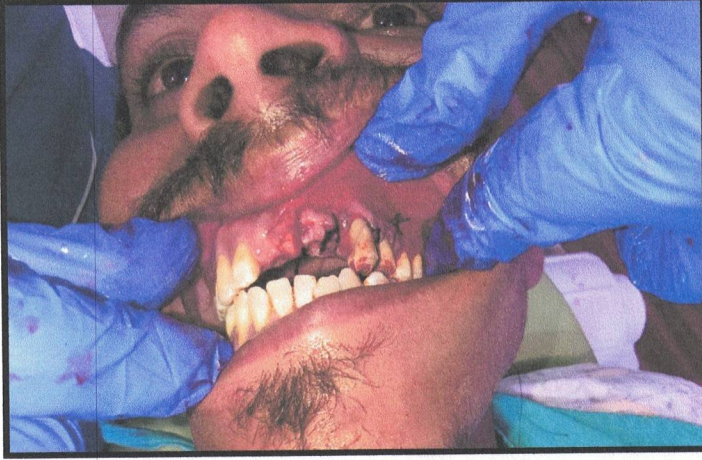

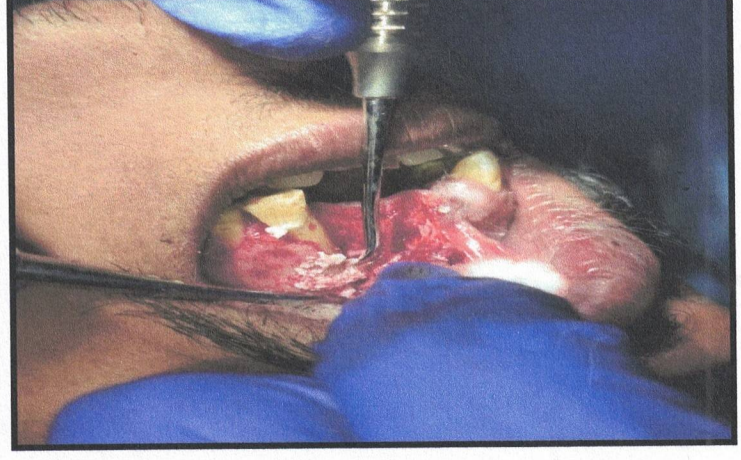

Prof. & Head
Dept. of Periodontics
S.B. Patil Institute For Dental
Sciences & Research, Bidar


PRINCIPAL
S.B. Patil Institute For
Dental Sciences & Research
Naubad, Bidar-585402 (K.S)

Ref.: SET/SBPIDSR/BDR/2026-27/

Date : 03/04/2026

ENDOCROWN

PATIENT NAME: MANJUNATH

OPD NUMBER: 11274



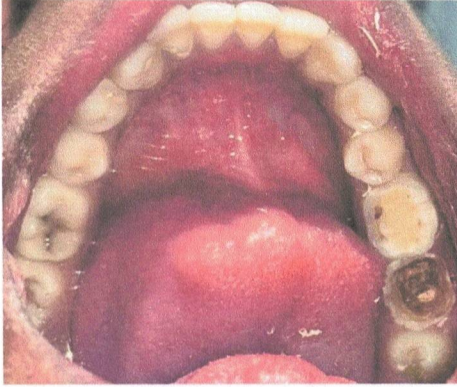

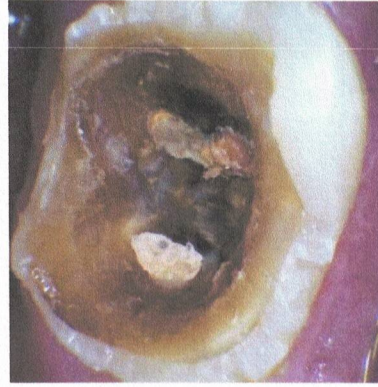

PRE OP INTRAORALVIEW
WRT 37



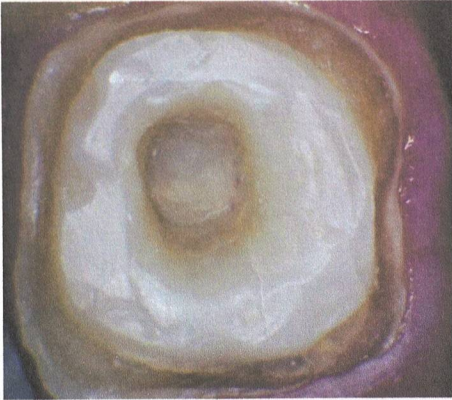

ENDOCROWN PREPARATION
WRT 37



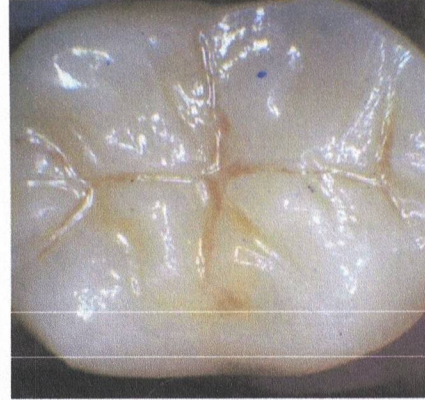

ENDOCROWN
CEMENTATION DONE 37


HEAD OF DEPARTMENT
Conservative Dentistry & Endodontics
S.B. Patil Institute for Dental Sciences
Research, BIDAR (Karnataka)


PRINCIPAL
S.B. Patil Institute For
Dental Sciences & Research
Naubad, Bidar-585402 (K.S)

Ref.: SET/SBPIDSR/BDR/2026-27/

Date : 06/07/2026

DEPARTMENT OF PEDODONTICS

SPECIAL CASES of June - 2026

MODIFICATION OF STAINLESS STEEL CROWN

PATIENT NAME: SHRIDHAR REDDY

OPD NO: 29129

Age: 7yr/ M

MINK & HILL MODIFICATION OF S S CROWN (OVERSIZED CROWN)

BAND & LOOP SPACE MAINTAINER

PATIENT NAME: NIYATI

OPD NO: 28658

Age: 5yr/ F



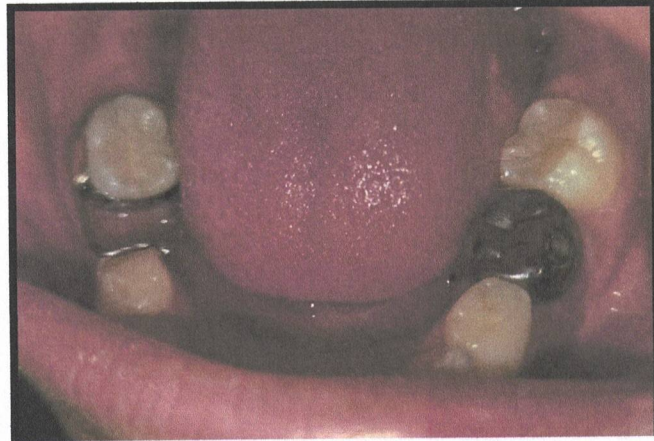

Principal
Dept. of Pedodontics
S. B. Patil Institute's
Dental Hospital BIDAR

Principal
PRINCIPAL
S.B. Patil Institute For
Dental Sciences & Research
Naubad, Bidar-585402 (K.S.)

Ref.: SET/SBPIDSR/BDR/2026-27/

Date : 27/06/2026

Department of oral medicine and radiology



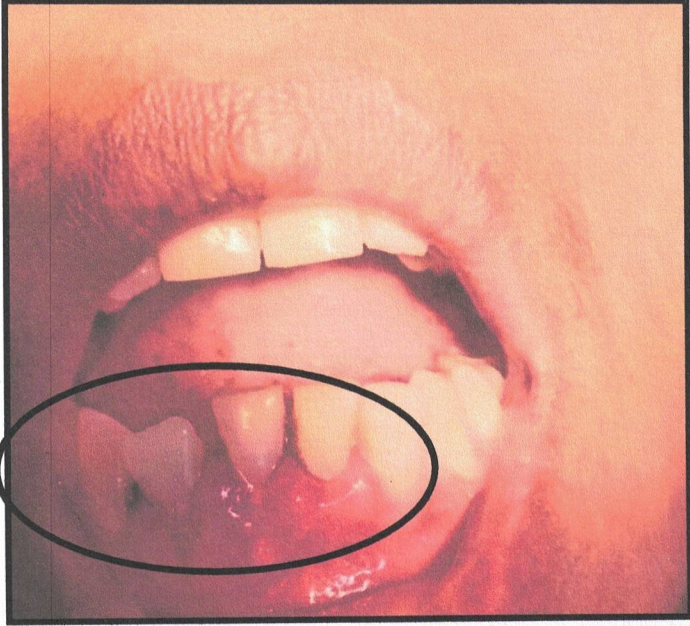

Inflammatory gingival enlargement



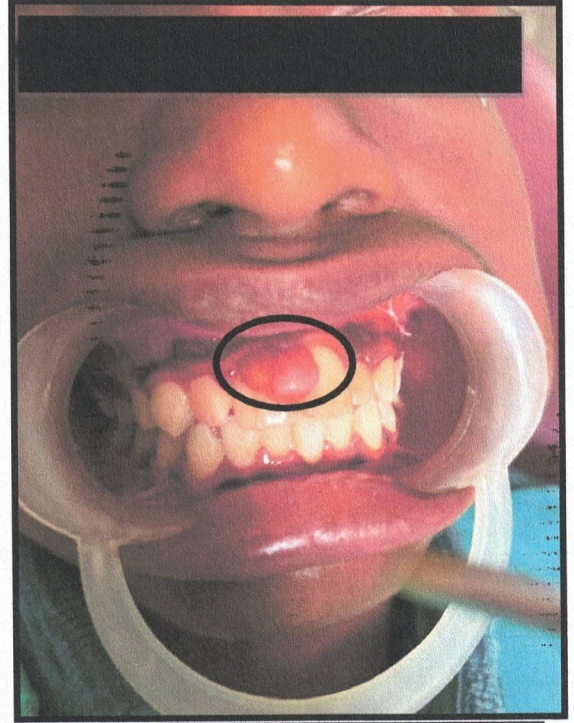

Pyogenic granuloma



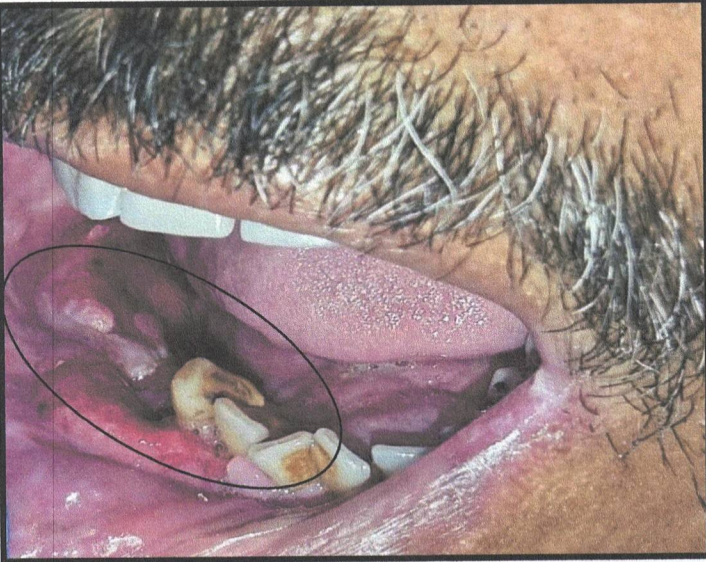

Carcinoma of buccal mucosa

[Signature]
Prof. & Head

Dept. of Oral Medicine
and Radiology

S.B. Patil Dental Hospital
BIDAR-585402

[Signature]
PRINCIPAL

S.B. Patil Institute For
Dental Sciences & Research
Naubad, Bidar-585402 (K.S)



Estd.: 1991

SOMANATH EDUCATIONAL TRUST'S

ಎಸ್. ಬಿ. ಪಾಟೀಲ ದಂತ ಮಹಾವಿದ್ಯಾಲಯ ಮತ್ತು ಸಂಶೋಧನಾ ಸಂಸ್ಥೆ ಬೀದರ
S. B. PATIL INSTITUTE FOR DENTAL SCIENCES & RESEARCH

BIDAR – 585 402 (KARNATAKA)

Accredited by National Assessment & Accreditation Council (NAAC)

(Recognized by National Dental Commission & Affiliated to Rajiv Gandhi University of Health Sciences)

Email: principalsbpdch@yahoo.co.in, Website: www.sbpatil dentalcollege.in

Ph.: 08482-232101, Fax: 08482-232101

Ref.: SET/SBPIDSR/BDR/2026-27/

Date: 27-06-2026

DENTAL HOSPITAL OPD

JUNE - 2026

MONTH	NEW PATIENTS	OLD PATIENTS	TOTAL
JUNE-2026	3330	2777	6107

Prof. & Head
Dept. of Oral Medicine
and Radiology
S.B. Patil Dental Hospital
BIDAR-585402

PRINCIPAL
S.B. Patil Institute For
Dental Sciences & Research
Naubad, Bidar-585402 (K.S)



SOMANATH EDUCATIONAL TRUST'S
S. B. PATIL INSTITUTE FOR DENTAL SCIENCES & RESEARCH
BIDAR - 585 402 (KARNATAKA)

(Affiliated to Rajiv Gandhi University of Health Sciences & Recognized by National Dental Commission)
DEPARTMENT OF MAXILLOFACIAL PROSTHODONTICS & IMPLANTOLOGY

Case Title: Complete Denture (Neutral Zone)

Date: 03/06/26

Patient Name: Tejamma

Age/Gender: 65y/F

Op No: 24664

Chief complaint: Patient c/o missing teeth in upper and lower teeth region of jaw

Diagnosis: Completely edentulous maxillary and mandibular arches

Treatment Plan: Complete Denture (Neutral Zone)

Treatment Done: Complete Denture (Neutral Zone)



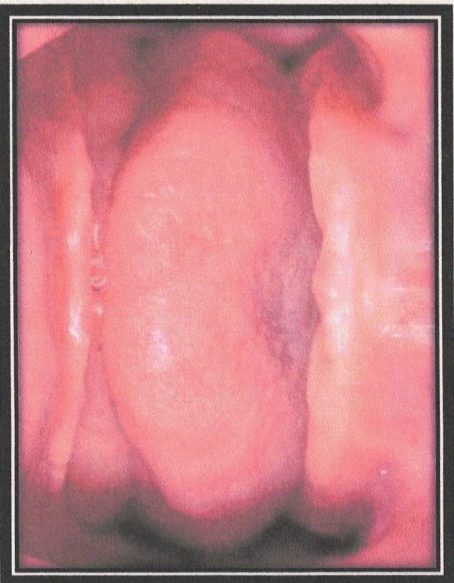

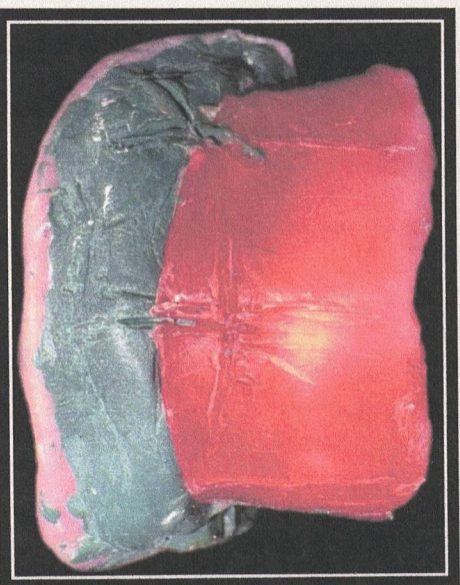

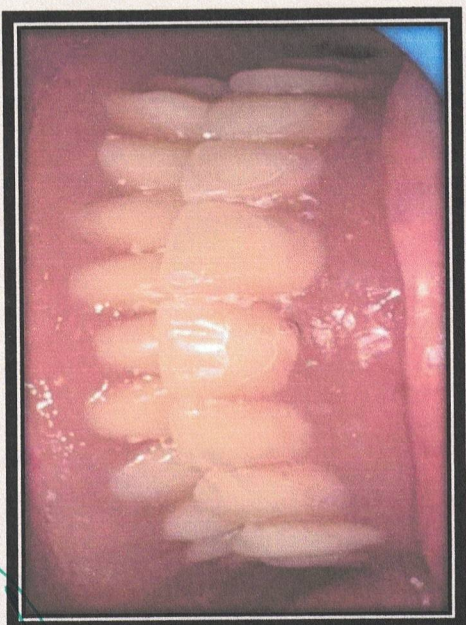

Preoperative photograph

PROFESSOR & HOD
Maxillofacial Implantology
Dental Sciences & Research
S.B. Patil Institute for Dental Sciences & Research
BIDAR, KARNATAKA

Jaw Relation

Denture Insertion

PRINCIPAL

S.B. Patil Institute For
Dental Sciences & Research
Naubad, Bidar-585402 (K.S)



SOMANATH EDUCATIONAL TRUST'S
S. B. PATIL INSTITUTE FOR DENTAL SCIENCES & RESEARCH
BIDAR - 585 402 (KARNATAKA)

(Affiliated to Rajiv Gandhi University of Health Sciences & Recognized by National Dental Commission)
DEPARTMENT OF MAXILLOFACIAL PROSTHODONTICS & IMPLANTOLOGY

Case Title: Implant prosthetic rehabilitation IRT lower arch

Date: 3/6/26

Patient Name: somnath

Age/Gender: 68/male

Op No: 2390

Chief complaint: Missing tooth IRT lower arch

Diagnosis: Partially edentulous IRT lower arch

Treatment Plan: Implants IRT lower arch

Treatment Done: Implant prosthetic rehabilitation IRT lower arch



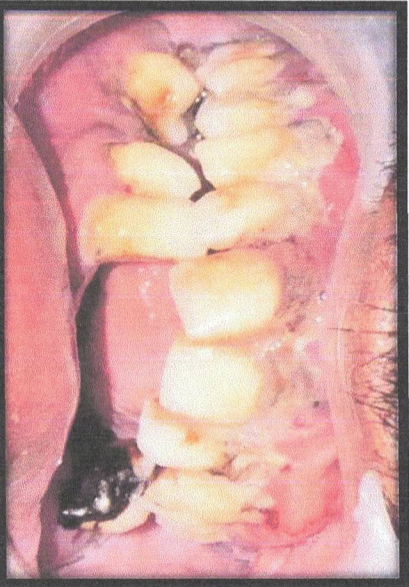

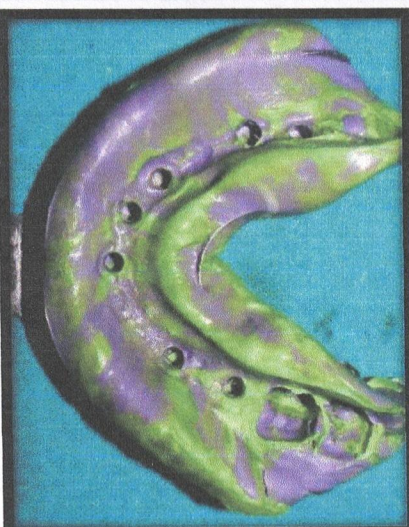

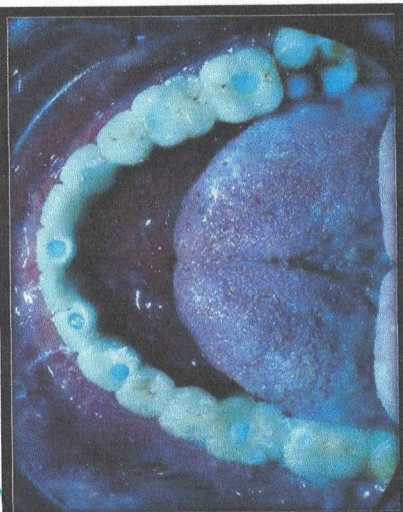

Pre-operative

PROFESSOR & HOD
Impression

Post-operative
Principal

Dept. of Prosthodontics & Maxillofacial Sciences & Research

Nanahad, Bidar-585402 (K



SOMANATH EDUCATIONAL TRUST'S
S. B. PATIL INSTITUTE FOR DENTAL SCIENCES & RESEARCH
BIDAR - 585 402 (KARNATAKA)

(Affiliated to Rajiv Gandhi University of Health Sciences & Recognized by National Dental Commission)
DEPARTMENT OF MAXILLOFACIAL PROSTHODONTICS & IMPLANTOLOGY

Case Title: Fiber post and core followed by 4 unit zirconia bridge

Date: 14/6/2026

Patient Name: Ashreen

Age/Gender: 21/F

Op No: 17676

Chief complaint: Patient complaint of discoloration of front teeth since one year

Diagnosis: Fractured root Irt 11, irreversible pulpitis Irt 12

Treatment Plan: Immediate implant Irt 11, followed by fiber post Irt 12 and crown Irt 12

Treatment Done: Extraction Irt 11, RCT Irt 12, 13, 21 flowed by fiber post Irt 12 and zirconia 4-unit fpd



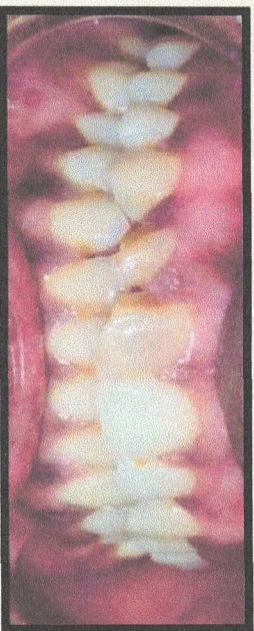

Pre operative



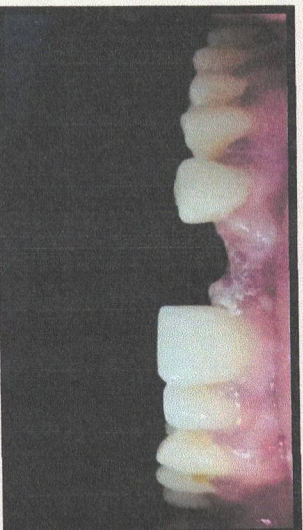

Fiber post and core build
up Irt 12



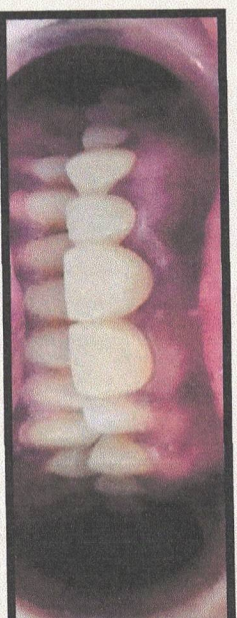

4 Unit zirconia bridge
with ovate pontic

PRINCIPAL

S.B. Patil Institute For
Dental Sciences & Research
Naubad, Bidar-585402 (K.



SOMANATH EDUCATIONAL TRUST'S
S. B. PATIL INSTITUTE FOR DENTAL SCIENCES & RESEARCH
BIDAR - 585 402 (KARNATAKA)

(Affiliated to Rajiv Gandhi University of Health Sciences & Recognized by National Dental Commission)
DEPARTMENT OF MAXILLOFACIAL PROSTHODONTICS & IMPLANTOLOGY

Case Title: Complete Denture (Flabby Ridge)

Date: 11/06/26

Patient Name: Rajkumar

Age/Gender: 54y/M

Op No: 2807

Chief complaint: patient c/o missing teeth in upper and lower teeth region of jaw

Diagnosis: Completely edentulous maxillary and mandibular arches

Treatment Plan: Complete Denture (Flabby Ridge)

Treatment Done: Complete Denture (Flabby Ridge)



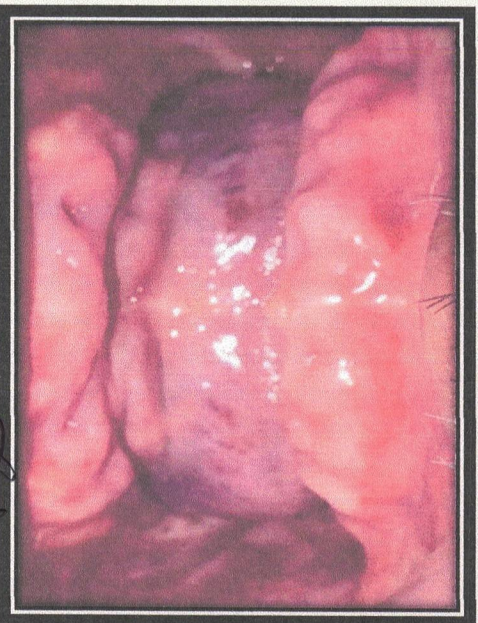

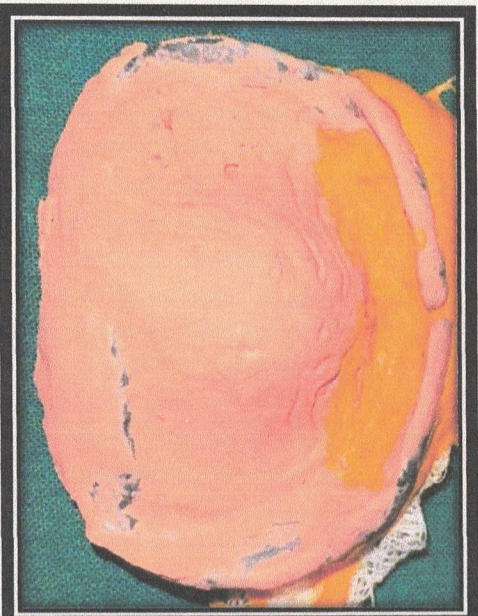

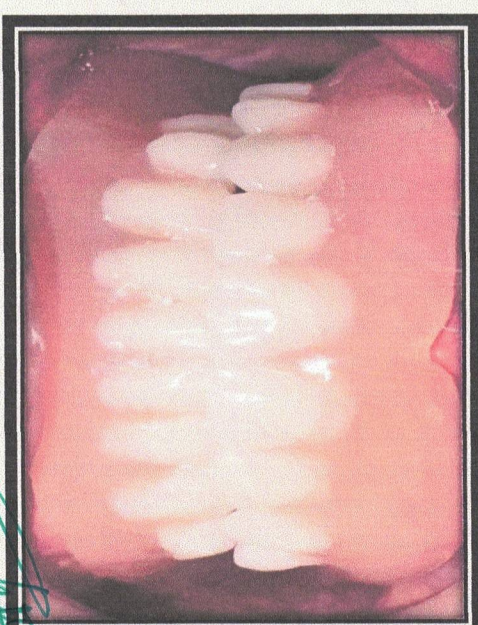

Preoperative photograph of Prosthodontics & Maxillofacial Implantology
S.B. Patil Institute for Dental Sciences & Research
BIDAR, KARNATAKA

Denture Insertion
Principal
Dental Sciences & Research
Bidar - 585 402 (Karnataka)